https://ijpgderma.org





**Original** Article

Indian Journal of Postgraduate Dermatology



# Dermoscopic Features of Perilesional Skin of Unstable Vitiligo: A Cross-Sectional Study

#### Charvi Chanana<sup>1</sup>, Niti Khunger<sup>2</sup>

<sup>1</sup>Department of Dermatology, Safdarjung Hospital,<sup>2</sup>Department of Dermatology and Sexually Transmitted Diseases, Vardhman Mahavir Medical College and Safdarjung Hospital, New Delhi, India.

#### \*Corresponding author:

Niti Khunger, Department of Dermatology and Sexually Transmitted Diseases, Vardhman Mahavir Medical College and Safdarjung Hospital, New Delhi, India.

#### drniti@rediffmail.com

Received : 16 December 2022 Accepted : 26 January 2023 Published : 07 February 2023

DOI 10.25259/IJPGD\_38\_2022

Quick Response Code:



# ABSTRACT

**Objectives:** Dermoscopy is a very useful tool in determining stability in vitiligo. Dermoscopic features of unstable vitiligo are trichrome appearance, comet tail appearance, star burst appearance, amoeboid pattern, nebular pattern, tapioca sago pattern and perifollicular hypopigmentation. Most studies are done on determining features of vitiligo lesions; however, there is lack of studies on dermoscopy in normal appearing perilesional skin. This would give an insight into the extent of the disease process, beyond the borders of skin lesions. We conducted a study on 100 unstable lesions of vitiligo and studied dermoscopic features in its perilesional skin. The objective of this study was to observe dermoscopic features of apparently normal perilesional skin in patients of unstable vitiligo.

**Materials and Methods:** A cross-sectional study was conducted in a tertiary care centre in New Delhi. We evaluated perilesional skin of 100 unstable vitiligo lesions over a span of 1 year. The perilesional skin has been defined as area within 5 cm of the lesion. Dermoscopy was performed using DERMLITE 4 Dermoscope at 10X magnification with inbuilt white light and polarised light. Polarised light was used to study changes in the pigmentary network and other patterns. We looked for features such as pigment network, perifollicular pigmentation, presence of leukotrichia, microkoebner phenomenon and satellite lesions in the perilesional skin.

**Results:** The study included a total of 100 unstable lesions. Majority of patients belonged to the age group of 18-30 years. Females outnumbered males (1.8:1). All cases had progressive disease and mean duration of disease was  $12.07 \pm 10$ . 85 years. Dermoscopic features of vitiligo were observed in 56% of patients even in normal appearing perilesional skin. The most common dermoscopic finding observed was reduced pigment network which was seen in 33% of cases. Perifollicular hypopigmentation and depigmentation were observed in 23 and two sites, respectively, while leukotrichia was seen at ten sites. Eight sites showed microkoebners phenomenon.

**Conclusion:** The perilesional apparently normal skin also shows signs of disease activity in cases of unstable vitiligo. Hence, perilesional skin should also be examined carefully with the dermoscope and topical treatment and targeted phototherapy should aim at covering the normal looking perilesional skin as well, at least within 5 cm of the borders of the skin lesions. Importantly, the perilesional skin should also be examined before surgery.

Keywords: Vitiligo, Unstable, Dermoscopy, Perilesional skin

# INTRODUCTION

Dermoscopy in vitiligo has been a topic of interest for many dermatologists as it can be a useful tool in determining stability. Features of unstable vitiligo include trichrome appearance, comet tail appearance, starburst appearance, amoeboid pattern, nebular pattern, tapioca sago pattern and perifollicular hypopigmentation.<sup>[1]</sup> Nirmal *et al.* have proposed criteria in determining stability in vitiligo using dermoscopic parameters known as 'BPLeFoSK criteria'. It takes into account border, pigment network,

This is an open-access article distributed under the terms of the Creative Commons Attribution-Non Commercial-Share Alike 4.0 License, which allows others to remix, transform, and build upon the work non-commercially, as long as the author is credited and the new creations are licensed under the identical terms. ©2023 Published by Scientific Scholar on behalf of Indian Journal of Postgraduate Dermatology

perilesional pigmentation and perifollicular pigmentation, satellite lesions and micro-Koebners phenomenon.<sup>[2]</sup>

Most studies are done on determining features of vitiligo lesions; however, there is lack of studies on dermoscopy in normal appearing perilesional skin. This would give an insight into the extent of the disease process, beyond the borders of skin lesions. It would also be useful in determining treatment area with targeted phototherapy with excimer lamp or laser. We conducted a study on 100 unstable lesions of vitiligo and studied dermoscopic features in its perilesional skin.

### Objectives

The objective of this study was to observe dermoscopic features of perilesional skin in patients of unstable vitiligo in determining extent of disease activity.

# MATERIALS AND METHODS

A cross-sectional study was conducted in a tertiary care centre in North India. We evaluated perilesional skin of 100 unstable vitiligo lesions over a span of 1 year. Ethical clearance was obtained from the Institutional Ethics Committee. The perilesional skin has been defined as area within 5 cm of the lesion.<sup>[3]</sup> Dermoscopy was performed using Dermlite DL4-4<sup>th</sup> Gen Dermoscope at 10X magnification with inbuilt white light and polarised light. Polarised light was used to study changes in the pigmentary network and other patterns.

Appearance of a new lesions, increase in the size of the lesions, or presence of Koebners phenomena was defined as unstable disease. We looked for features such as pigment network, perifollicular pigmentation, presence of leukotrichia, microkoebners, features of unstable vitiligo and satellite lesions in the perilesional skin.

# RESULTS

The study included a total of 100 unstable lesions. Majority of patients belonged to the age group of 18–30 years followed by 41–50 years and 31–40 years. Females outnumbered males (1.8:1). The most common site was abdomen and back (seen in 55 cases), followed by legs (seen in 30 cases) and hands (seen in 15 cases). All cases had progressive disease and

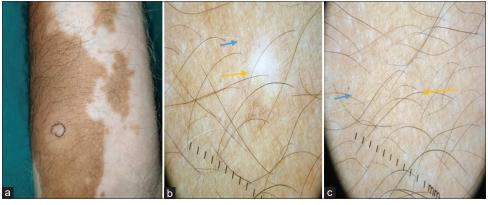

**Figure 1:** (a) Clinical photograph showing depigmented macules on the left arm. (b) Dermoscopic picture of lesion showing structureless area with absent pigment network and amoeboid border (as shown by yellow arrow) and leukotrichia (as shown by blue arrow). (c) Dermoscopic picture of perilesional skin showing leukotrichia (as shown by blue arrow) and perifollicular depigmentation (as shown by yellow arrow).



**Figure 2:** (a) Clinical photograph showing depigmented macules on abdomen. (b) Dermoscopic picture of lesion showing structureless area with absent pigment network and irregular border (as shown by blue arrow). (c) Dermoscopic picture of perilesional skin showing reduced pigmented network and perifollicular depigmentation (as shown by yellow arrow).

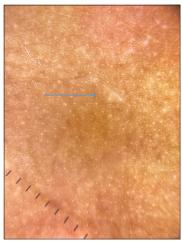

**Figure 3:** Microkoebners phenomenon seen in perilesional skin by Dermlite DL4 (as seen by blue arrow).



**Figure 4:** Dermoscopy of perilesional vitiligo skin showing subtle perifollicular hypo and depigmentation (blue arrows).

| Table 1: Dermoscopic findings in perilesional skin of vitiligo. |                        |                                     |
|---|------------------------|-------------------------------------|
| Dermoscopic pattern   | Dermoscopic<br>finding | Number of patients ( <i>n</i> =100) |
| Pigment network   | Reduced                | 33                                  |
|   | Normal                 | 67                                  |
| Perifollicular  | Hypopigmentation       | 23                                  |
| pigmentation  | Normopigmentation      | 75                                  |
|   | Hyperpigmentation      | 0                                   |
|   | Depigmentation         | 2                                   |
| Microkoebners   | Present                | 8                                   |
|   | Absent                 | 92                                  |
| Satellite lesion  | Present                | 3                                   |
|   | Absent                 | 97                                  |
| Leukotrichia  | Present                | 10                                  |
|   | Absent                 | 90                                  |

disease duration varied from 1 year to more than 20 years. Mean duration of disease was  $12.07 \pm 10.85$  years.

Dermoscopic features of vitiligo were observed in 56% of patients even in normal appearing perilesional skin. The most common dermoscopic finding observed was reduced pigment network which was seen in 33 out of 100 perilesional sites [Figure 1]. Perifollicular hypopigmentation and depigmentation were observed in 23 and 2 sites, respectively, while leukotrichia was seen at ten sites [Figure 2]. Microkoebners phenomenon was observed in 8 sites [Figure 3]. Perifollicular depigmentation was very subtle in some areas [Figure 4]. Results are shown in [Table 1].

# DISCUSSION

Dermoscopy of vitiligo lesions is a well-studied topic; however, studies on dermoscopic features of perilesional skin in vitiligo are lacking. Dermoscope is a noninvasive adjunctive tool which can aid in confirmation of vitiligo and help in differentiating it from other causes of hypomelanosis.<sup>[4]</sup> More importantly, dermoscopy is rapidly gaining ground as an important adjunct tool to evaluate disease activity and monitor progress. Dermoscopic features such as marginal hyperpigmentation, reticulate pigmentation and perifollicular pigmentation suggest stable disease, while features such as trichrome border, star burst appearance, microkoebners phenomenon, perifollicular hypopigmentation and comet tail appearance and tapioca sago appearance are associated with unstable disease.<sup>[1,5-</sup> <sup>7]</sup> This study conducted on 100 cases of unstable vitiligo showed that dermoscopic features of vitiligo were observed in as high as 56% of patients in normal looking perilesional skin. Features of unstable vitiligo like microkoebners phenomenon, leukotrichia, perifollicular depigmentation and reduced pigment network were observed in normal appearing perilesional skin. Vitiligo is considered as an autoimmune disease. The disease activity is not only limited to the lesion but the perilesional skin also shows signs of activity. Dermoscope is a very helpful adjunctive tool which can aid in detecting signs of unstability which cannot be seen by naked eye. As stability of vitiligo is an important criterion which determines treatment both medical and surgical, it is essential to identify activity of the disease. Studies have shown that perilesional skin of vitiligo patients which have shown basal cell vacuolation and epidermal atrophy is suggestive of disease activity.<sup>[8]</sup> There are reports of perifollicular depigmentation and leukotrichia in normal looking skin indicating impending vitiligo.<sup>[9]</sup>

Hence, it is important to examine the perilesional skin in patients with unstable vitiligo and determine treatment accordingly. Lesions which appear apparently stable but do not respond to therapy, or show poor response to surgery or recurrence, require thorough examination of perilesional skin to look for signs of disease activity and instability. Topical treatment and targeted phototherapy should be extended to the perilesional skin as well. Before taking up patient for vitiligo surgery, the perilesional skin should be thoroughly examined to see any signs of instability.

# Limitation

Follow-up of the patients was not studied.

# CONCLUSION

The perilesional apparently normal skin also shows signs of disease activity in cases of unstable vitiligo. Hence, perilesional skin should also be examined carefully with the dermoscope and treatment, topical and targeted phototherapy should aim at covering the normal looking perilesional skin as well, at least within 5 cm of the borders of the skin lesions. Importantly, the perilesional skin should also be examined before surgery.

### Declaration of patient consent

The authors certify that they have obtained all appropriate patient consent.

### Financial support and sponsorship

Nil.

# **Conflicts of interest**

There are no conflicts of interest.

# REFERENCES

1. Thatte SS, Khopkar US. The utility of dermoscopy in the diagnosis of evolving lesions of vitiligo. Indian J Dermatol

Venereol Leprol 2014;80:505-8.

- Nirmal B, Antonisamy B, Peter CV, George L, George AA, Dinesh GM. Cross-sectional study of dermatoscopic findings in relation to activity in vitiligo: BPLeFoSK criteria for stability. J Cutan Aesthet Surg 2019;12:36-41.
- 3. Brazzelli V, Muzio F, Antoninetti M, Villani S, Donadini F, Altomare A, *et al.* The perilesional skin in vitiligo: A colorimetric *in vivo* study of 25 patients. Photodermatol Photoimmunol Photomed 2008;24:314-7.
- 4. Bambroo M, Pande S, Khopkar US. Dermoscopy in the differentiation of idiopathic guttate hypomelanosis (IGH). In: Khopkar U, editor. Dermoscopy and Trichoscopy in Diseases of the Brown Skin: Atlas and Short Text. New Delhi, India: Jaypee Brothers Medical Publishers; 2012. p. 97-103.
- Chandrashekhar L. Dermoscopy: A tool to assess stability in vitiligo. In: Khopkar U, editor. Dermoscopy and Trichoscopy in Diseases of the Brown Skin: Atlas and Short Text. New Delhi, India: Jaypee Brothers Medical Publishers; 2012. p. 112-3.
- 6. Jha AK, Sonthalia S, Lallas A, Chaudhary RK. Dermoscopy in vitiligo: Diagnosis and beyond. Int J Dermatol 2018;57:50-4.
- 7. Purnima G, Gudivada NA, Narasimharao TV. Dermoscopy-a tool to assess stability in vitiligo. Int J Contemp Med Res 2017;4:2066-8.
- Bakry OA, Samaka RM, Shehata W, Elsawah BF, Seleit I. Histopathological changes in lesional and perilesional vitiligo skin. The Egypt. J Hosp Med 2021;84:1971-8.
- 9. Sonthalia S, Sarkar R, Arora R. Novel dermoscopic findings of perifollicular depigmentation and evolving leukotrichia in areas of clinically unaltered pigmentation: An early predictive sign of impending vitiligo! Pigment Int 2014;1: 28-30.

How to cite this article: Chanana C, Khunger N. Dermoscopic features of perilesional skin of unstable vitiligo: A cross-sectional study. Indian J Postgrad Dermatol 2023;1:9-12.