

Indian Journal of Postgraduate Dermatology



Image Correspondence

Ehler Danlos syndrome

Madhvi Trivedi¹, Rajesh Dutt Mehta¹, Bhikam Chand Ghiya¹, Prasoon Soni¹

Department of Dermatology, Venereology and Leprosy, S P Medical College, Bikaner, Rajasthan, India.

*Corresponding author: Madhvi Trivedi, Department of Dermatology, Venereology and Leprosy, S

P Medical College, Bikaner, Rajasthan, India.

trivedimadhvi24@gmail.com

Received: 23 December 2022 Accepted: 09 January 2023 Published: 07 February 2023

DOI

10.25259/IJPGD_43_2022

Quick Response Code:



A 37-year-old male presented to skin department with complaint of multiple scars and lesion on chest. On dermatological examination, multiple well-defined and atrophic scars were present on forehead and cheeks. Epicanthal folds were also prominent [Figure 1a]. Multiple cigarette paper scars were present over both wrists, forehands, and knees [Figure 1b]. Multiple skin colored to white colored well-defined 1 cm \times 2 cm papules identified as spheroids were present on the upper chest [Figure 1c]. Skin stretching revealed hyperextensible skin with normal recoil [Figure 1d]. Skin was soft and there was history of skin fragility. Joint mobility was normal. Systemic

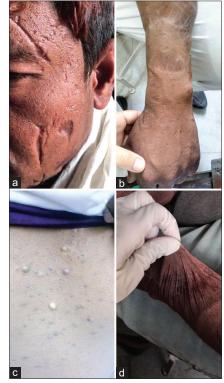

Figure 1: (a) Scars on face and epicanthal folds. (b) Cigarette paper scars on wrist and forearm. (c) Subcutaneous spheroids. (d) Hyperextensible skin.

This is an open-access article distributed under the terms of the Creative Commons Attribution-Non Commercial-Share Alike 4.0 License, which allows others to remix, transform, and build upon the work non-commercially, as long as the author is credited and the new creations are licensed under the identical terms. ©2023 Published by Scientific Scholar on behalf of Indian Journal of Postgraduate Dermatology

examination was normal. There was no history of bleeding tendency. Family history was also not significant.

We considered a diagnosis of Ehler Danlos system and reviewed the crtieria for the same as mentioned below:

- Major criteria
 - 1. Skin hyperextensibilty and atrophic scarring
 - 2. Generalized joint hypermobility.
- Minor criteria
 - 1. Easy bruising
 - Soft and doughy skin
 - Skin fragility 3.
 - 4. Molluscoid pseudotumors
 - Subcutaneous spheroids
 - Hernia (or history thereof) 6.
 - 7. Epicanthal folds
 - Complications of joint hypermobility 8.
 - Family history of first degree relative who meets clinical criteria.

Our patient fulfilled one major and four minor criteria. Confirmatory molecular testing for mutations in gene encoding type V collagen (COL5A1 and COL5A2) is necessary for the final diagnosis but it could not be done due to lack of availability of resources.

Declaration of patient consent

The authors certify that they have obtained all appropriate patient consent.

Financial support and sponsorship

Nil.

Conflicts of interest

There are no conflicts of interest.

How to cite this article: Trivedi M, Mehta RD, Ghiya BC, Soni P. Ehler Danlos syndrome. Indian J Postgrad Dermatol 2023;1:63-4.