

Indian Journal of Postgraduate Dermatology

Article in Press

Image Correspondence

Pemphigoid Gestationis in a Primigravida

Gajanand M. Antakanavar¹, Amar Bahadur¹, Lekshmi P. Kumar¹

¹Department of Dermatology, Maulana Azad Medical College, New Delhi, India.

*Corresponding author:

Gajanand M. Antakanavar, Department of Dermatology, Maulana Azad Medical College, New Delhi, India.

gajanand.hooli@gmail.com

Received: 23 December 2024 Accepted: 11 January 2025 EPub Ahead of Print: 17 March 2025

DOI

10.25259/IJPGD_258_2024

Quick Response Code:



A 24-year primigravida with 8 months of pregnancy presented with multiple erythematous to urticated plaques associated with tense bullae over abdomen and extremities for 15 days. The patient had severe itching; however, it did not affect her sleep. There was no personal history of any skin disorders, allergies, taking any medications or fever. On examination, there were multiple erythematous and oedematous erythematous plaque studded with multiple papules and vesicles distributed at abdomen including periumbilical area, and bilateral lower limb and upper limb [Figure 1a and b]. There were multiple tense bullae present at both legs. The histopathological examination of the bullae (leg) revealed [Figure 1c and d] a large

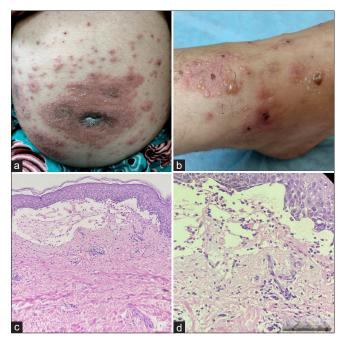

Figure 1: (a and b) Multiple erythematous, urticated plaques with vesicles and bullae, predominantly distributed over the abdomen, with classic involvement of the periumbilical area and both lower limbs. (c and d) Histopathology image (Haematoxylin and Eosin stain ×100) subepidermal split which contains hyalin material along with few inflammatory cells consisting of lymphocytes, plasma cells and eosinophils (×400).

This is an open-access article distributed under the terms of the Creative Commons Attribution-Non Commercial-Share Alike 4.0 License, which allows others to remix, transform, and build upon the work non-commercially, as long as the author is credited and the new creations are licensed under the identical terms. ©2025 Published by Scientific Scholar on behalf of Indian Journal of Postgraduate Dermatology

subepidermal blister filled with eosinophilic material. The infiltration of the surrounding tissue was characterised by a pauci-inflammatory response, predominantly consisting of lymphocytes, plasma cells and eosinophils, with no evidence of acantholysis. Antenatal ultrasonography was as per the gestational age. Final diagnosis of pemphigoid gestationis was made. Then, the patient had started on prednisolone 0.5 mg/kg/day along with oral antihistamines, which was lowered gradually over 4-5 weeks. The patient had significant relief in symptoms.

Ethical approval: Institutional Review Board approval is not required.

Declaration of patient consent: The authors certify that they have obtained all appropriate patient consent.

Financial support and sponsorship: Nil.

Conflicts of interest: There are no conflicts of interest.

Use of artificial intelligence (AI)-assisted technology for manuscript preparation: The authors confirm that there was no use of artificial intelligence (AI)-assisted technology for assisting in the writing or editing of the manuscript and no images were manipulated using AI.

How to cite this article: Antakanavar GM, Bahadur A, Kumar LP. Pemphigoid Gestationis in a Primigravida. Indian J Postgrad Dermatol. doi: 10.25259/IJPGD_258_2024