https://ijpgderma.org





Letter to Editor

Indian Journal of Postgraduate Dermatology



## Excising Persistent Discoid Lupus Erythematosus Lesions: Nipping Evil in the Bud

Tanya Jain<sup>1</sup>, Astha Arora<sup>1</sup>, Savi Aneja<sup>1</sup>, G. P. Thami<sup>1</sup>

<sup>1</sup>Department of Dermatology, Government Medical College and Hospital, Chandigarh, India.

\*Corresponding author:

## Dear Editor,

Tanya Jain, Department of Dermatology, Government Medical College and Hospital, Chandigarh, India.

jain.tanya310@gmail.com

Received: 07 May 2024 Accepted: 08 October 2024 EPub Ahead of Print: 27 November 2024 Published: 07 February 2025

**DOI** 10.25259/IJPGD 71 2024

Quick Response Code:



Discoid lupus erythematosus (DLE) presents as erythematous scaly patches that heal with atrophy, pigmentary changes and scarring predominantly over photo-exposed sites.<sup>[1]</sup> DLE lesions are at risk of developing squamous cell carcinoma (SCC) with an incidence of 2.3–3.3% which is four-fold as compared to the general population and interval of developing SCC from DLE is 4–20 years.<sup>[1,2]</sup> The most common site of this malignant transformation is scalp followed by lips.<sup>[3]</sup> Hypertrophic or verrucous DLE lesions are more associated with malignant transformation, hence making total excision a more reliable treatment option. In past, long-standing verruciform lesions of DLE with no obvious progression responded favourably to surgical excision with minimal recurrence.<sup>[4]</sup> A similar approach was followed for persistent, treatment refractory lesion in our patient.

A 65-years-old female, a known case of DLE on treatment since 6 years with potent topical corticosteroids and hydroxychloroquine complained of a persistent single erythematous, scaly nodulo-plaque lesion surrounded by hypopigmentation and hyperpigmented border on the centre of lower lip [Figure 1a]. Biopsy from the lesion in March 2022 was reported as consistent with DLE. She was treated with hydroxychloroquine and methotrexate along with three injections of intralesional steroid but no improvement was observed till August 2022. It was then decided to excise the lesion as a therapeutic measure and allow healing by secondary intention. The wound healed well with secondary intention in 1 month [Figure 1b]. The histopathology of the excised lesion showed malignant changes developing moderately differentiated SCC showing a hyperkeratotic epidermis which, at places, was hyperplastic and dysplastic along with invasive tumour with keratin pearls [Figure 2]. The patient was referred to radiation oncology for further management.

DLE patients are at higher risk of developing SCC and various risk factors have been associated including chronic immunosuppressive drugs, ultra-violet exposure, chronic inflammation, low melanin, human papilloma virus and chronic scarring. Skin pigmentation has a protective effect due to melanin but lower lip is more prone to develop changes due to direct photo exposure and deficiency of pigment.<sup>[1]</sup>

When the patient presents with clinical findings like long standing lesions, lesions at high risk sites (scalp, lips, face and forearm), lesions showing rapid evolution and morphology such as raised, hyperkeratotic, verrucous, ulcerative and erosive lesion with resistance to conventional treatment the lesion should be kept under surveillance. Histopathologic clues toward malignant transformation depicting verruca like or epitheliomatous hyperplasia like findings should also encourage the clinician to take a step back from mainstream management protocols and planned for wide local excision.

This is an open-access article distributed under the terms of the Creative Commons Attribution-Non Commercial-Share Alike 4.0 License, which allows others to remix, transform, and build upon the work non-commercially, as long as the author is credited and the new creations are licensed under the identical terms. ©2025 Published by Scientific Scholar on behalf of Indian Journal of Postgraduate Dermatology

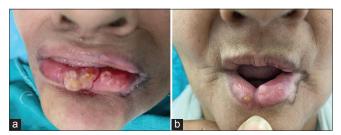

Figure 1: (a) Before excision. (b) Post excision at 4 weeks.

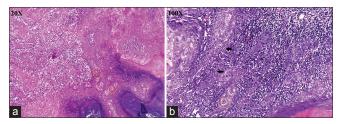

**Figure 2:** (a) Histopathological examination at ×20 showing a hyperplastic and dysplastic epithelium with tumour cells. Tumour cells are moderately differentiated anaplastic squamous cells with hyperchromatic nuclei, inconspicuous nucleoli and moderate amount of cytoplasm. Keratin pearls are seen (yellow circles). (b) Histopathological examination at ×100 showing tumour cells (black arrows) and keratin pearls (yellow circles).

Similar cases where histopathology at initial instance reported hypertrophic or verrucous changes but on followup showed features of moderately or poorly differentiated SCC have been reported.<sup>[5]</sup> It was observed in our case that biopsies at interval of few months showed varied findings suggesting that if and whenever feasible excision must be planned for such lesions as incisional biopsy may miss areas undergoing malignant transformation.

To conclude, histopathological findings of SCC in excised DLE lesion teach that excision of such long-standing DLE

lesions is more beneficial and accurate as both a diagnostic and therapeutic measure.

Ethical approval: Institutional Review Board approval is not required.

**Declaration of patient consent:** The authors certify that they have obtained all appropriate patient consent.

Financial support and sponsorship: Nil.

Conflicts of interest: There are no conflicts of interest.

Use of artificial intelligence (AI)-assisted technology for manuscript preparation: The authors confirm that there was no use of artificial intelligence (AI)-assisted technology for assisting in the writing or editing of the manuscript and no images were manipulated using AI.

## REFERENCES

- 1. Grover S, Murthy PS, Rajagopal R, Jalpota YP, Sudha KV. Discoid Lupus Erythematosus leading to Squamous Cell Carcinoma. Med J Armed Forces India 2007;63:184-5.
- 2. Zaalberg A, Moradi Tuchayi S, Ameri AH, Ngo KH, Cunningham TJ, Eliane JP, *et al.* Chronic Inflammation Promotes Skin Carcinogenesis in Cancer-Prone Discoid Lupus Erythematosus. J Invest Dermatol 2019;139:62-70.
- Bhat MR, Hulmani M, Dandakeri S, Kambil SM, Gatti R. Disseminated Discoid Lupus Erythematosus Leading to Squamous Cell Carcinoma. Indian J Dermatol 2012;57:158-61.
- Eskreis BD, Eng AM, Furey NL. Surgical Excision of Traumainduced Verrucous Lupus Erythematosus. J Dermatol Surg Oncol 1988;14:1296-9.
- Ee HL, Ng PP, Tan SH, Goh CL. Squamous Cell Carcinoma Developing in Two Chinese Patients with Chronic Discoid Lupus Erythematosus: The Need for Continued Surveillance. Clin Exp Dermatol 2006;31:542-4.

How to cite this article: Jain T, Arora A, Aneja S, Thami GP. Excising Persistent Discoid Lupus Erythematosus Lesions: Nipping Evil in the Bud. Indian J Postgrad Dermatol. 2025;3:90-1. doi: 10.25259/IJPGD\_71\_2024