https://ijpgderma.org





Letter to Editor

Indian Journal of Postgraduate Dermatology



Glandular Cheilitis Showing Excellent Response with Therapeutic Combination of Intralesional Steroid with Topical Tacrolimus

Parul Bansal¹, Akash Agarwal¹, Maitreyee Panda¹

¹Department of Dermatology, Institute of Medical Sciences and Sum Hospital, Bhubaneswar, Orissa, India.

*Corresponding author:

Akash Agarwal, Department of Dermatology, Institute of Medical Sciences and Sum Hospital, Bhubaneswar, Orissa, India.

akash.22.1995@gmail.com

Received: 15 March 2024 Accepted: 16 June 2024 EPub Ahead of Print: 01 August 2024 Published: 23 August 2024

DOI 10.25259/IJPGD_39_2024

Quick Response Code:



Dear Editor,

A 16-year-old male presented to the dermatology outpatient department with persistent lip swelling associated with intermittent pain and difficulty in lip movements for 2 months. Complaints of adherent crust formation along with lips sticking together on waking up in the morning hours were also present. There was no history of altered bowel movements or fever with chronic cough associated with night sweats. The patient denied a history of repeated lip licking, or manipulation of lips. Previous treatment with oral and topical antibiotics was not satisfactory. There were two similar episodes in the past which resolved on itself within 1 month. On examination, multiple thick yellowish crusting overlying a background of erythematous oedematous lips was seen, predominantly over the lower lip. On palpation, lips were rubbery in consistency. There was no evidence of scarring or lip deformity. On pressing the lips, a few areas depicted extrusion of mucoid discharge [Figure 1a]. On soaking the lips with saline, crusts were removed with difficulty which revealed a glistening erythematous oedematous surface [Figure 1b]. Oral cavity examination revealed poor oro-dental hygiene associated with a foul smell. No other mucosae were involved.

Differential diagnoses of glandular cheilitis, granulomatous cheilitis, contact cheilitis, exfoliative and actinic cheilitis were considered. Granulomatous cheilitis was considered due to persistent oedematous lip swellings; however, it was ruled out due to background erythema, pain and excessive crusting. The diffuse involvement of both lips and a lack of sandpaper-like feel or ulceration over lips were against the diagnosis of actinic cheilitis. A bacterial culture from the discharge showed no growth. Mantoux test was non-reactive and chest X-ray revealed no abnormality. Routine blood investigations including C-reactive protein and erythrocyte sedimentation rate were within normal limits. A punch biopsy from the lower lip revealed focal micro abscess formation with lymphohistiocytic inflammatory infiltrate; however, no minor salivary gland or granuloma could be identified [Figure 2a and b]. There were no features of solar elastosis, or epidermal dysplasia ruling out components of coexisting actinic cheilitis. The patient was apprehensive regarding a repeat biopsy. A patch test was performed which was negative. The neuropsychiatric evaluation did not reveal any underlying psychological cause. Based on the above findings, a clinical diagnosis of a simple type of glandular cheilitis was made. He was started with intralesional triamcinolone acetonide (ILTAC) 40 mg, topical tacrolimus and regular petroleum jelly application. The patient reported significant improvement within 1 week of the above medication [Figure 3a]. He is currently under remission with once-a-month ILTAC and

This is an open-access article distributed under the terms of the Creative Commons Attribution-Non Commercial-Share Alike 4.0 License, which allows others to remix, transform, and build upon the work non-commercially, as long as the author is credited and the new creations are licensed under the identical terms. ©2024 Published by Scientific Scholar on behalf of Indian Journal of Postgraduate Dermatology

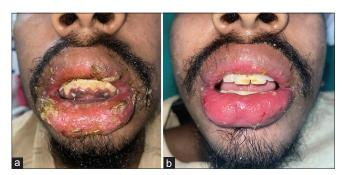

Figure 1: (a) Erythematous oedematous swelling of lips with adherent yellowish crusts showing mucoid discharge from a few areas on squeezing. (b) Underlying erythematous oedematous glistening surface of both lips on removal of crusts with saline-soaked gauze.

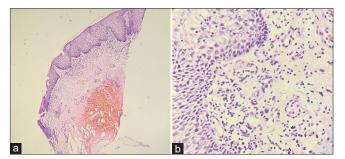

Figure 2: (a) Photomicrograph reveals stratified squamous epithelium with irregular acanthosis, oedematous subepithelial stroma with areas of haemorrhage in deeper aspects of the stroma [Haematoxylin and eosin (H&E) stain, ×10]. (b) Irregular acanthosis with mild transcytosis of lymphocytes and polymorphs with perivascular and interstitial inflammation comprised of lymphocytes and plasma cells. No granuloma or minor salivary glands could be found (H&E stain, ×40).

topical tacrolimus therapy [Figure 3b]. He has been advised for strict photoprotection and to avoid lip licking and smoking.

Glandular cheilitis is an uncommon idiopathic inflammatory condition involving the minor salivary glands of the lips. Classically, three subtypes have been described which include – simplex, superficial suppurative and deep suppurative.^[1] The disease is commoner in men with a 1.8:1 ratio. It is regarded as a pre-malignant condition especially the deep suppurative variant with reports of its association with squamous cell carcinoma. Chronic ductal hyperplasia and ectasia drive the disease pathogenesis with inflammation of the glandular parenchyma, leading to a flow of mucin-rich saliva from the ductal openings that leave crusted lesions on drying.^[2]

According to the criteria proposed by Reiter *et al.*, only two clinical and one histopathological criterion (presence of chronic inflammation) was found in our case. No visible

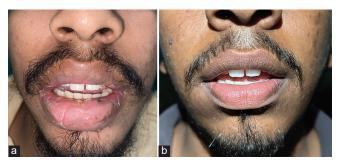

Figure 3: (a) Significant improvement in erythema and oedema after 1 week post-intralesional triamcinolone injection and topical tacrolimus application. (b) Complete remission observed at 1-month follow-up.

minor salivary glands or ducts could be identified. In many cases of glandular cheilitis, the ducts can be normal in size, depth and histology; therefore, a biopsy might not always be diagnostic.^[3]

Managing glandular cheilitis poses challenges due to its chronic relapsing nature. Various treatments have been attempted; however, definite guidelines are lacking. Topical options encompass corticosteroids, calcineurin inhibitors and antibiotics such as fusidic acid and mupirocin. Oral agents, including doxycycline, clofazimine and oral steroids, aim to reduce inflammation. Few reports of successful therapy with intralesional steroids have also been documented. Sugaya and Migliari reported significant improvement in a single case following two injections of 10 mg triamcinolone 1 month apart followed by topical tacrolimus ointment as maintenance therapy.^[4] Lederman reported treating a case of recurrent glandular cheilitis with intralesional dexamethasone weekly which resulted in a reduction of the severity of the swelling over 4 weeks.^[5] Surgical intervention involving labial vermilionectomy and dissection of minor salivary glands is often the therapy of choice. Here, in our case, we used a combination of ILTAC injection and topical tacrolimus with rapid improvement and sustained remission.

Glandular cheilitis represents a rare clinical entity that needs to be appropriately diagnosed and promptly treated given the functional and psychological impairment. Our case depicts the successful use of a less described cost-effective therapeutic modality for the management of this rare condition.

Ethical approval

Institutional Review Board approval is not required.

Declaration of patient consent

The authors certify that they have obtained all appropriate patient consent.

Financial support and sponsorship

Nil.

Conflicts of interest

There are no conflicts of interest.

Use of artificial intelligence (AI)-assisted technology for manuscript preparation

The authors confirm that there was no use of artificial intelligence (AI)-assisted technology for assisting in the writing or editing of the manuscript and no images were manipulated using AI.

REFERENCES

1. Volonté M, Barbaccia V, Bonelli A, Brazzelli V. Deep Suppurative Glandular Cheilitis: A Pediatric Case Report. JAAD Case Rep 2023;38:75-8.

- Butt FM, Chindia ML, Rana FS, Ashani A. Cheilitis Glandularis Progressing to Squamous Cell Carcinoma in an HIV-infected Patient: Case Report. East Afr Med J 2007;84: 595-8.
- Reiter S, Vered M, Yarom N, Goldsmith C, Gorsky M. Cheilitis Glandularis: Clinical-histopathological Diagnostic Criteria. Oral Dis 2011;17:335-9.
- Sugaya N, Migliari D. Cheilitis Glandularis of Both Lips: Successful Treatment with a Combination of an Intralesional Steroid Injection and Tacrolimus Ointment. Case Rep Dent 2018;2018:9169208.
- 5. Lederman D. Suppurative Stomatistis Glandularis. Oral Surg Oral Med Oral Pathol 1994;78:319-22.

How to cite this article: Bansal P, Agarwal A, Panda M. Glandular Cheilitis Showing Excellent Response with Therapeutic Combination of Intralesional Steroid with Topical Tacrolimus. Indian J Postgrad Dermatol. 2024;2:171-3. doi: 10.25259/IJPGD_39_2024