



Indian Journal of Postgraduate Dermatology

Article in Press

Case Report

Worn-Down Nails: A Rare Entity

Sakshi Gaba¹, Laxman Besra¹, Hemanta Kumar Kar¹

¹Department of Dermatology, Kalinga Institute of Medical Science, KIIT University, Bhubaneswar, Odisha, India.

*Corresponding author:

Sakshi Gaba, Department of Dermatology, Kalinga Institute of Medical Science, KIIT University, Bhubaneswar, Odisha, India.

sakshigaba5@gmail.com

Received: 16 February 2024 Accepted: 15 August 2024 EPub Ahead of Print: 26 October 2024 Published:

DOI

10.25259/IJPGD_27_2024

Quick Response Code:



ABSTRACT

This case report discusses a rare condition known as bidet nail syndrome, characterised by worn-down triangular nails resulting from repetitive rubbing against bidet porcelain during genital area cleaning. The patient, a 35-yearold male pharmacist, presented with splitting and redness in the nail plates of both big toes, attributed to tight and anteriorly covered shoes. Clinical examination revealed a triangular area of nail thinning with slight redness and a thin brown line along the edges. Dermoscopic findings indicated nail bed reddening, enlarged capillaries and small areas of bleeding corresponding to nail thinning. The provisional diagnosis included worn-down nails, lacquer nails and onychoteiromania, with the final confirmation of worn-down nails. The patient showed significant improvement after changing footwear, emphasising the importance of lifestyle modifications. The bidet nail syndrome, initially described in 1999, is associated with chronic scratching or manual labour, with susceptibility to nail plate damage varying among individuals. This case underscores the need for dermatologists to recognise and differentiate worn-down nails from similar conditions, enabling accurate diagnosis and avoiding unnecessary treatments. Overall, bidet nail syndrome is a self-limiting condition, emphasising the importance of a thorough medical history for effective management.

Keywords: Worn-down nails, Bidet nails, Lacquer nails, Onychoteiromania, Dermoscopy

INTRODUCTION

Worn-down triangular nails may indicate brittle nails resulting from occupational or selfinduced causes. One type of worn-down nails, called bidet nails, may occur due to frequent rubbing against bidet porcelain during genital area cleaning.[1] Since nail plates are non-living and keratinised structures, they cannot regenerate after injury, which can result in permanent nail plate ailments. These ailments may recover as the nail grows out or is removed.

CASE REPORT

A male pharmacist, aged 35, visited the dermatology outpatient department with a problem of splitting and redness in the nail plates of both his big toes, which had been going on for 2 months. The symptoms began with redness and splitting at the central distal end of both nails and continued to progress over the past 2 months. However, there has been no significant progression observed in the past 15 days and he did not experience any discomfort [Figure 1]. The patient attributes the onset of the condition to a change of shoes 7 months prior and continues to wear the same shoes [Figure 2]. There is no history of fungal infection of the nails or use of nail lacquer.

During the examination, it was observed that both big toes had a triangular area of nail thinning and slight redness in the centre of the end furthest from the foot, where the thinning

This is an open-access article distributed under the terms of the Creative Commons Attribution-Non Commercial-Share Alike 4.0 License, which allows others to remix, transform, and build upon the work non-commercially, as long as the author is credited and the new creations are licensed under the identical terms. ©2024 Published by Scientific Scholar on behalf of Indian Journal of Postgraduate Dermatology

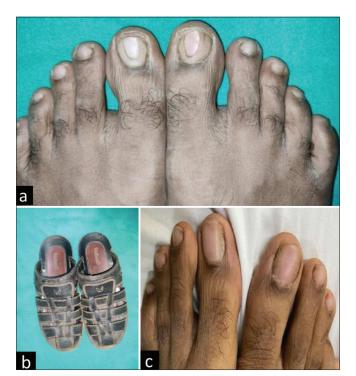

Figure 1: (a) Triangular area of thinning and redness seen on both great toe nails, (b) anteriorly closed shoes and (c) improvement after changing the shoes.

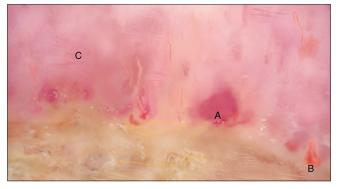

Figure 2: Dermoscopy shows (A) few microhemorrhages, (B) few dilated capillaries and (C) background erythema.

was most pronounced. The edges of the triangle were marked by a thin brown line. The nail were not visibly splitting, and overall, the nails looked healthy and were properly trimmed.

On examination, the provisional diagnosis of worn-down nails, lacquer nails and onychoteiromania was considered. However, since there was no history of continuous rubbing of the nails or application of lacquer, the diagnosis of worndown nails was confirmed.

On examination of the nail with a dermoscope, it was observed that the nail bed had reddening with enlarged capillaries and small areas of bleeding that corresponded with

thinning. The diagnosis of worn-down nails was concluded based on both the physical examination and dermoscopic findings. The patient was advised to wear footwear with a broad and spacious toe area. After 2 months of changing shoes, the patient showed significant improvement, suggesting that the cause was repetitive accidental rubbing from tight and closed-toe shoes.

DISCUSSION

The 'worn-down nail syndrome', also known as the bidet nail, was initially described in 1999 by Baran and Moulin. This condition mainly affects individuals with chronic scratching or those who perform manual labour. Clinically, the nails exhibit gradual thinning of the distal nail plate with a base on the distal free margin, making the nails appear shiny and worn at the end. The nail bed becomes inflamed, resulting in erythema.[2]

Not all individuals who undergo repetitive mechanical trauma, as mentioned earlier, will develop worn-out nails, suggesting that there is a personal susceptibility to damage to the nail plate.[3] Piraccini et al. found this nail condition in 14 of their patients. However, other causes of worn-down nails exist, such as repetitive mechanical trauma, individual intrinsic susceptibility to nail plate damage and excessive rubbing of the nails with nail filers or clothes. [4]

This condition should be distinguished from 'Lacquer nail', which is caused by excessive rubbing of the nail plate with topical antifungal nail lacquers and 'Onychoteiromania', which is a compulsive disorder that causes excessive filing or rubbing of the nail surface.[5]

CONCLUSION

Worn-down nails mimic other nail conditions, but a medical history is crucial for accurate diagnosis. Lifestyle changes can reverse this self-limiting condition without treatment. Dermatologists should recognise worn-down nails to avoid unnecessary tests and treatment.

Ethical approval

Institutional Review Board approval is not required.

Declaration of patient consent

Patient's consent not required as patients identity is not disclosed or compromised.

Financial support and sponsorship

Nil.

Conflicts of interest

There are no conflicts of interest.

Use of artificial intelligence (AI)-assisted technology for manuscript preparation

The authors confirm that there was no use of artificial intelligence (AI)-assisted technology for assisting in the writing or editing of the manuscript, and no images were manipulated using AI.

REFERENCES

Baran R, Moulin G. The Bidet Nail: A French Variant of the Worn-down Nail Syndrome. Br J Dermatol 1999; 140:377.

- Baltazard T, Goettmann S. Bidet Nail Syndrome: Report of a Typical Case. Dermatol Online J 2017;23:13030/qt4325z6rc.
- Kumar P, Savant SS, Hassan S, Das A, Barman PD. Worndown Nails Affecting Toe Nails. Indian J Dermatol 2016; 61:341.
- Piraccini BM, Tullo S, Iorizzo M, Rech G, Tosti A. Triangular Worn-down Nails: Report of 14 Cases. G Ital Dermatol Venereol 2005;140:161-4.
- Rigopoulos D, Charissi C, Belyayeva-Karatza, Gregoriou S. Lacquer Nail. J Eur Acad Dermatol Venereol 2006;20: 1153-4.

How to cite this article: Gaba S, Besra L, Kar HK. Worn-Down Nails: A Rare Entity. Indian J Postgrad Dermatol. doi: 10.25259/IJPGD_27_2024